



# **Clinical Insight on Warfarin Induced Diffuse Alveolar Haemorrhage: A Case Report**

**G. Harine<sup>a\*</sup>, S. Jeevitha<sup>a</sup> and S. Suresh<sup>b</sup>**

<sup>a</sup> C. L. Baid Metha College of Pharmacy, the Tamil Nadu Dr. MGR Medical University, Chennai,  
Tamil Nadu, India.

<sup>b</sup> Department of Pulmonary and Critical Care Medicine, Gleneagles Global Health City,  
Chennai, India.

## **Authors' contributions**

*This work was carried out in collaboration among all authors. All authors read and approved the final manuscript.*

## **Article Information**

DOI: 10.9734/IJMPCR/2023/v16i3333

## **Open Peer Review History:**

This journal follows the Advanced Open Peer Review policy. Identity of the Reviewers, Editor(s) and additional Reviewers, peer review comments, different versions of the manuscript, comments of the editors, etc are available here: <https://www.sdiarticle5.com/review-history/98763>

**Received: 21/02/2023**

**Accepted: 24/04/2023**

**Published: 29/04/2023**

**Case Study**

## **ABSTRACT**

**Background:** Diffuse alveolar haemorrhage (DAH) is a serious condition which requires a medical emergency. A contributing factor to DAH is anticoagulant treatment. Warfarin has been used as prophylaxis and treatment of venous thrombosis, thromboembolic complications from atrial fibrillation or cardiac valve replacement. Warfarin-induced diffuse alveolar haemorrhage is a serious medical condition. Initially, the diagnosis of DAH and for other pulmonary conditions clinical presentation and chest X-ray were enough to suggest the diagnosis.

**Case Report:** In this report a 72-year-old female patient with a history of Coronary Artery Disease (CAD), Hypertension, and surgical procedure of Aortic Valve Replacement (AVR) and Percutaneous Transluminal Coronary Angioplasty (PTCA). She was on warfarin therapy for 5 years and was admitted to the hospital for severe cough, haemoptysis and dyspnoea. DAH was suspected clinically and confirmed by Computed Tomography (CT) chest and bronchoscopy. The

\*Corresponding author: E-mail: [harineegunasekaran@gmail.com](mailto:harineegunasekaran@gmail.com);

patient required treatment with non-invasive ventilation and fresh frozen plasma and other supportive care. Early diagnosis and treatment are highlighted in our case and an anticoagulation reversal is required. Therefore, it is important to carefully monitor patients receiving warfarin therapy for the main symptoms of such an incident and to start treatment as soon as possible in order to reduce mortality.

**Keywords:** *Diffuse alveolar haemorrhage; warfarin; anticoagulants; bronchoscopy; PT-INR.*

## **ABBREVIATIONS**

<b>ABG:</b>	<i>Arterial Blood Gas</i>
<b>ADR:</b>	<i>Adverse Drug Reaction</i>
<b>AF:</b>	<i>Atrial Fibrillation</i>
<b>ARDS:</b>	<i>Acute Respiratory Distress Syndrome</i>
<b>AVR:</b>	<i>Aortic Valve Replacement</i>
<b>BAL:</b>	<i>Bronchoalveolar Lavage</i>
<b>BIPAP:</b>	<i>Biphasic Positive Airway Pressure</i>
<b>BP:</b>	<i>Blood Pressure</i>
<b>CAD:</b>	<i>Coronary Artery Disease</i>
<b>CRP:</b>	<i>C-Reactive Protein</i>
<b>CT:</b>	<i>Computed Tomography</i>
<b>DAH:</b>	<i>Diffuse Alveolar Haemorrhage</i>
<b>FRI:</b>	<i>Friday</i>
<b>Hb:</b>	<i>Hemoglobin</i>
<b>ICU:</b>	<i>Intensive Care Unit</i>
<b>INR:</b>	<i>International Normalized Ratio</i>
<b>IU:</b>	<i>International Unit</i>
<b>IV:</b>	<i>Intravenous</i>
<b>K:</b>	<i>Potassium</i>
<b>LCx:</b>	<i>Left Circumflex</i>
<b>Mg:</b>	<i>Milligram</i>
<b>MON:</b>	<i>Monday</i>
<b>Na:</b>	<i>Sodium</i>
<b>NIV:</b>	<i>Non-invasive Ventilation</i>
<b>pCO<sub>2</sub>:</b>	<i>Partial Carbon dioxide</i>
<b>pO<sub>2</sub>:</b>	<i>Partial Oxygen</i>
<b>pH:</b>	<i>Potential of Hydrogen</i>
<b>PPI:</b>	<i>Proton Pump Inhibitors</i>
<b>PR:</b>	<i>Pulse Rate</i>
<b>PRBC:</b>	<i>Packed Red Blood Cells</i>
<b>Procal:</b>	<i>Procalcitonin</i>
<b>PT:</b>	<i>Prothrombin Time</i>
<b>PTCA:</b>	<i>Percutaneous Transluminal Coronary Angioplasty</i>
<b>Q6H:</b>	<i>Every 6 hours</i>
<b>Q8H:</b>	<i>Every 8 hours</i>
<b>RF:</b>	<i>Respiratory Failure</i>
<b>RR:</b>	<i>Respiratory Rate</i>
<b>RT:</b>	<i>Ryle's Tube</i>
<b>S1S2:</b>	<i>Sound 1 Sound 2</i>
<b>SAT:</b>	<i>Saturday</i>
<b>SPO<sub>2</sub>:</b>	<i>Saturation of Peripheral Oxygen</i>
<b>SUN:</b>	<i>Sunday</i>
<b>TLC:</b>	<i>Total Leukocyte Count</i>
<b>VKORC1:</b>	<i>Vitamin K epoxide Reductase Complex 1</i>
<b>X-Ray:</b>	<i>Radiography</i>

## 1. INTRODUCTION

Diffuse Alveolar Haemorrhage (DAH) is a definite clinicopathologic syndrome of pulmonary haemorrhage that usually originates from the pulmonary microcirculation, which includes the alveolar capillaries, arterioles and venules [1]. The occurrence of this is due to the disruption of the alveolar-capillary basement membrane which leads to the collection of red blood cells in the intra-alveolar region. A contributing factor of DAH is anticoagulant treatment. People may have multiple concurrent ailments especially older individuals are affected more, and thus frequently receive multiple medications. Hence, side effects and ADRs are an issue with medication [2].

Warfarin is a once-daily oral anticoagulant medication which is commonly used to treat and prevent blood clots. It competitively inhibits the vitamin K epoxide reductase complex 1 (VKORC1), an enzyme which is responsible for activating vitamin K in the body. The onset of action is 24 – 72 hrs and peak therapeutic effect is seen in 5-7 days after initiation. However, the patient's International Normalized Ratio (INR) increase within 36 – 72 hrs after treatment initiation. The dose-response among patients varies and depends on interpatient differences. Significant haemorrhage and bleeding are serious adverse effects of warfarin. Periodic blood testing of the patient's prothrombin time (PT) and international normalized ratio (INR) is recommended to ensure the safety and efficacy of the medication and also to reduce the risk of adverse effect during warfarin therapy [3].

We report a case of DAH associated with warfarin medication. In this case report, we

discuss an uncommon and potentially fatal side effect of warfarin: widespread alveolar bleeding.

## 2. PRESENTATION OF CASE

A 72-year-old female patient arrived at the emergency room complaining of a cough that had persisted for five days, hemoptysis, and shortness of breath for two days prior to admission. She had previously undergone AVR 24 years prior and PTCA in January 2023. She also had a history of CAD and hypertension dating back 24 years. Since 2017, she had been receiving treatment with warfarin at doses of 3 mg every five days and 4 mg every two days. Her INR was measured once per week, and her doses were modified when necessary. The most recent INR that was recorded was 3.23 one week before hospitalization.

Upon admission vital signs were recorded as follows: BP - 160/90mmHg, PR - 77bpm, RR - 20 cycles/min, SPO2 - 65% without O2 and 97% after initiating 8L of O2/min. On physical examination, she was conscious, and oriented. In Cardiac auscultation, regular S1 and S2 were noted. A pulmonary examination revealed bilateral crepitation and wheezing. Pedal edema was noted on bilateral legs.

At the emergency department, the patient was initially treated with IV antibiotics, diuretics, and nebulization and advised to start intermittent BIPAP with oxygen support. CT Chest did show (Fig. 1) confluent patches of consolidation in the right lung with the air-space nodular opacity in bilateral lungs indicates likely infective, cardiomegaly, and few prominent mediastinal lymph nodes. For further management patient was shifted to Intensive Care Unit.

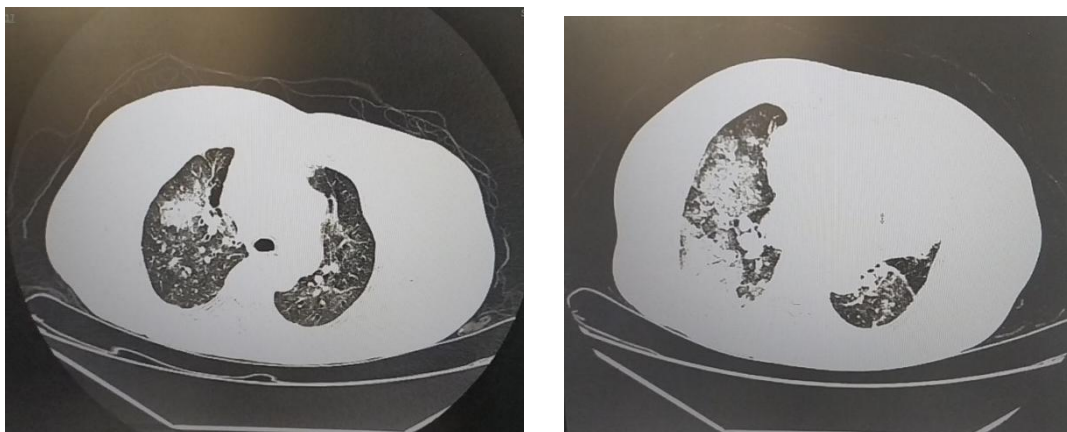

**Fig. 1. CT Chest showing confluent patches of consolidation in the right lung with the air-space nodular opacity in bilateral lungs indicates likely infective, cardiomegaly, and few prominent mediastinal lymph nodes (Day 1)**

Laboratory data were reported as Hb - 8.1g/dl(13-15g/dl), TLC - 9140cells/mm<sup>3</sup> (4000-11000 cells/mm<sup>3</sup>), Platelet count - 212000 cells/mm<sup>3</sup>(150000-450000cells/mm<sup>3</sup>), Procal - 0.095, CRP - 28mg/L(0-5.0 mg/L), Na - 135mmol/L(136-145mmol/L), K - 4.39mmol/L (3.5-5.1mmol/L), Blood urea - 46mg/dl(13-43mg/dl), Creatinine - 0.83mg/dl(0.9-1.3mg/dl), PT - 31.7sec (11.1-12.9secs), INR 2.72(0.8-1.2) and liver function test were normal.

With DAH as a main diagnosis, due to respiratory distress, the patient was supported with NIV and fed by RT. Initially, the anticoagulant Heparin 2500IU was started followed by the patient experiencing hemoptysis and nasal bleeding thus anticoagulant was withheld. In view of anemia (Hb - 6.7), 1 unit PRBC was transfused and post-Hb was 8.0. Due to no further bleeding complaints, Heparin 2500IU was restarted Q6H on day 4. On day 7, Heparin dose was increased to 5000IU Q8H. As the patient reported mild blood-stained sputum on day 8, Chest X-ray was taken (Fig. 2) which shows infiltrates in the right lung, left lower lobe collapse, and cardiomegaly also to rule out blood/mucus clots and

Bronchoscopy was done (Fig. 3), it showed blood clots occluded in the left main bronchus, thus the anticoagulant dose was reduced again to 2500IU and continued. PT/INR was monitored and its timeline is shown in (Fig. 4). The patient was symptomatically better, hence was weaned off from NIV on day 12 to intermittent BIPAP with oxygen support. Repeat Chest X-ray revealed (Fig. 2) left lobe collapse consolidation, cardiomegaly hence planned for another Bronchoscopy which showed left lower lobe blood clots occlusion and bronchial toileting done also no active bleed was found. The patient was treated with IV antibiotics, IV PPI, IV steroids, Nebulized bronchodilators, antihypertensives and supportive medications including intermittent BIPAP with oxygen, and other nutritional supplements, RT feed was switched to oral feed on day 15 and clinically better hence planned for discharge. Her course in the hospital was 18 days with an ICU stay for 13 days, a ward stay for 5 days and got discharged. Follow up Chest X-ray was done (Fig. 5) after 10 days of discharge and it shows a normal radiographic imaging



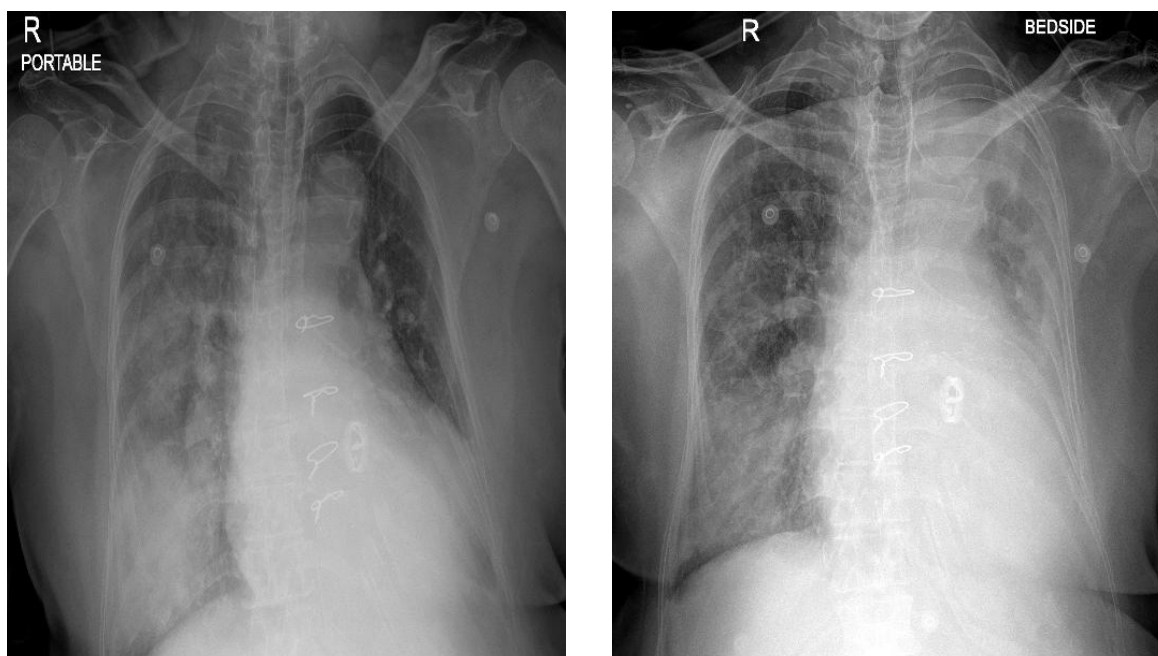

**Fig. 2. Chest X-ray on day 4 and day 11 which shows infiltrates in the right lung, left lower lobe collapse, cardiomegaly and left lobe collapse consolidation, cardiomegaly respectively**

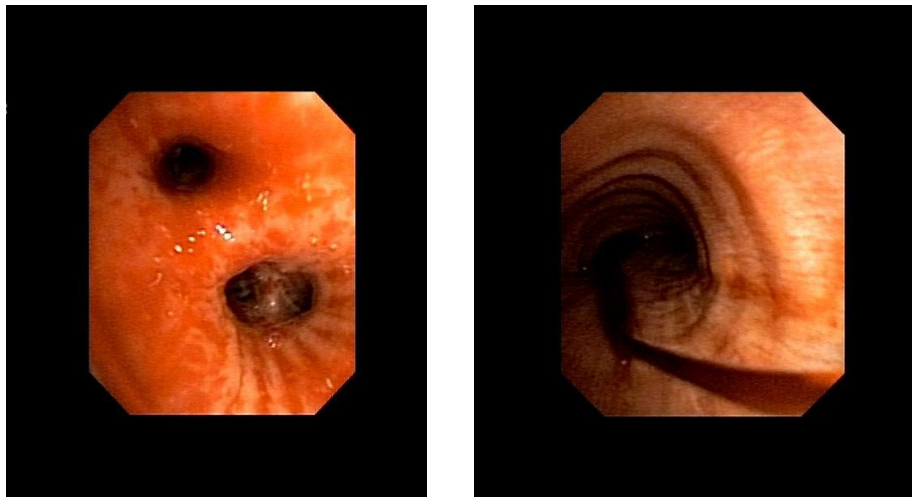

Fig. 3. Bronchoscopy showed blood clots occluded in the left main bronchus (Day 8)

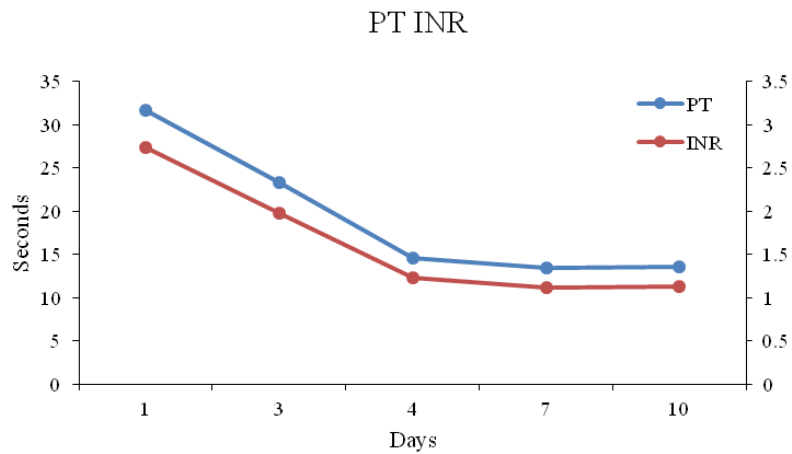

Fig. 4. Coagulation parameters during admission in Hospital  
PT-Prothrombin Time; INR-International Normalized Ratio

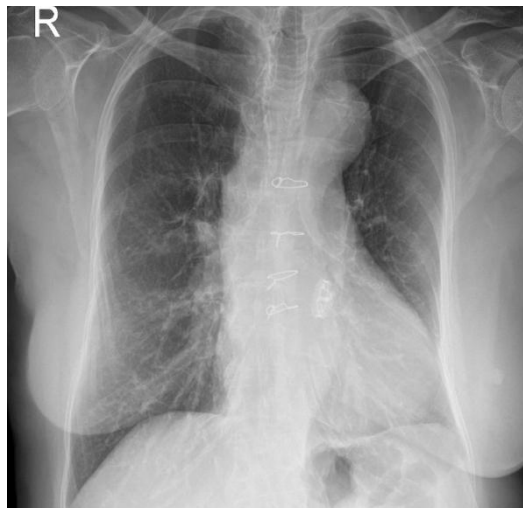

Fig. 5. Follow up Chest X-ray was done after 10 days of discharge and it shows a normal radiographic imaging

**Table 1. Arterial Blood Gas**

Days	pH	pCO2(mmHg)	pO2(mmHg)	pHCO3(mEq/L)
1	7.34	55.8	98.6	29.4
2	7.31	73.3	108	36
7	7.26	96.7	74.8	42.7
10	7.39	62.3	74.4	37.7
13	7.39	56.7	82.5	34.2

ABG was monitored regularly throughout admission. ABG-Arterial Blood Gas

### 3. DISCUSSION

In patients with DAH, the prognosis is often dismal and the in-hospital mortality ranges from 20% to 100% [4]. Clinical conditions which are known to cause DAH includes immunological mediated such as systemic vasculitis, rheumatoid arthritis, systemic lupus erythematosus, Goodpasture syndrome, antiphospholipid syndrome, Bechet's disease and nonimmunological mediated include drugs, toxins, bleeding disorders and malignancy [5]. DAH is presented with hemoptysis, anemia, diffuse lung infiltrates and acute respiratory failure. Hemoptysis may be absent in one-third of patients with DAH [5]. Diagnosis of DAH is often critical which requires thorough and thoughtful approach to appropriate management.

In a report, Borjian et.al.(2020) have presented a case of DAH in a 41-year-old female patient who had a history of mitral valve replacement 10 years ago and had been under warfarin therapy (warfarin 7.5 mg/ day) since then. Patient claimed no history of altered INR level until prior admission in which she diagnosed with warfarin-induced DAH. After taking amoxicillin for sinusitis con-cominantly with warfarin she developed symptoms of shortness of breath and excessive cough [6]. A similar case reported by Larsen et.al.(2014) also showed a patient presented with dental bleeding and prolonged INR following dental procedure who was treated for a dental abscess along with amoxicillin/clavulanate [7].

Heffler et al. (2016) also described a case of DAH in a patient receiving warfarin therapy (1.25 mg/day) for AF who had hematuria at the time of admission as a result of a self-increased dosage of warfarin (5 mg/day) taken 8 days earlier [8].

In our report, although she was taking warfarin for 6 years (3mg MON-SAT and 4mg SUN) she didn't experience any liable INR as there was proper monitoring of PT/INR, this event occurred only after her surgical procedure of PTCA to LCx where the dose was modified to 4mg MON-SAT

and 3 mg SUN. In order to avoid life-threatening complications of warfarin therapy, it is of the utmost importance to be conscious of drug interactions.

Furthermore, the patient was put on intermittent BIPAP with oxygen support which was due to type 2 respiratory failure. Hence ABG was monitored regularly which is tabulated (Table 1) and pressure was modified accordingly.

Initially, the diagnosis of DAH and for other pulmonary conditions clinical presentation and chest X-ray were enough to suggest the diagnosis. Over time, CT scans evolved for the better visualization of parenchymal lung findings. However, BAL samples from flexible fibre-optic bronchoscopy remain a better diagnostic tool for DAH which will show the presence of hemosiderin stains within the alveolar macrophage [9]. In this case, we firmly believe that the instantaneous diagnosis made possible by fibre-optic bronchoscopy and the prompt therapeutic measures helped to save this woman's life.

The patient has type 2 respiratory failure; hence ARDS is one of the possible diagnosis. But type 2 RF, which causes hypercapnia, is a prevalent factor in DAH. Since our patient's medical background did not point to any other possible causes, we determined that DAH was caused by warfarin toxicity.

### 4. CONCLUSION

Drug-induced coagulation disorder in patients can have life-threatening consequences. The three key aspects of the diagnostic and treatment of drug-induced DAH are highlighted in our case. First, early and immediate diagnosis is required. The BAL was used in our instance to validate the diagnosis because it is frequently regarded as the gold standard. Second, because DAH has a high mortality rate, treatment should start as soon as possible, with coagulopathy reversal serving as the main component of the

management plan. Third, better oxygenation to support the patient's respiration and ventilation support if required.

## CONSENT

Written informed consent was obtained from the patient regarding the publishing of his anonymized clinical and paraclinical data in the current study.

## ETHICAL APPROVAL

As per international standard or university standard written ethical approval has been collected and preserved by the author(s).

## COMPETING INTERESTS

Authors have declared that no competing interests exist.

## REFERENCES

1. Park MS. Diffuse alveolar hemorrhage. Tuberculosis and Respiratory Disease (Seoul). 2013;74(4):151–62.
2. Itoh M, Oh-Ishi S, Nemoto K, Senba S, Adachi H, Kishi K, Nakamura H, Takahashi H. A case of diffuse alveolar hemorrhage associated with tegafur plus uracil and warfarin therapy. Clinical Medicine Insights: Case Reports. 2011;4:CCRep-S8522.
3. Patel S, Singh R, Preuss CV, et al. Warfarin. [Updated 2023 Feb 25]. In: StatPearls [Internet]. Treasure Island (FL): StatPearls Publishing; 2023.
4. De Prost N, Parrot A, Picard C, Ancel PY, Mayaud C, Fartoukh M, Cadranel J. Diffuse alveolar haemorrhage: factors associated with in-hospital and long-term mortality. European Respiratory Journal. 2010;35(6):1303-11.
5. Kunal S, Bagarhatta R, Singh S, Sharma SK. Warfarin-induced diffuse alveolar hemorrhage: Case report and a review of the literature. Lung India: Official Organ of Indian Chest Society. 2019;36(6):534.
6. Borjian S, Hakkak N, Borjian MA. A rare case of Diffuse Alveolar Hemorrhage (DAH) due to warfarin toxicity. Romanian journal of internal medicine. 2020;58(1):35-9.
7. Larsen TR, Gelaye A, Durando C. Acute warfarin toxicity: An unanticipated consequence of amoxicillin/clavulanate administration. The American journal of case reports. 2014;15:45.
8. Heffler E, Campisi R, Ferri S, Crimi N. A bloody mess: an unusual case of diffuse alveolar hemorrhage because of warfarin overdose. American journal of therapeutics. 2016;23(5): e1280-3.
9. Waness A, Aldabbagh T, Harakati M. Diffuse alveolar haemorrhage secondary to warfarin therapy for atrial fibrillation: a case report and literature review. Case Reports. 2009;2009: bcr0820080757.

© 2023 Harine et al.; This is an Open Access article distributed under the terms of the Creative Commons Attribution License (<http://creativecommons.org/licenses/by/4.0>), which permits unrestricted use, distribution, and reproduction in any medium, provided the original work is properly cited.

Peer-review history:

The peer review history for this paper can be accessed here:  
<https://www.sdiarticle5.com/review-history/98763>